LAYERS OF THE UTERUS

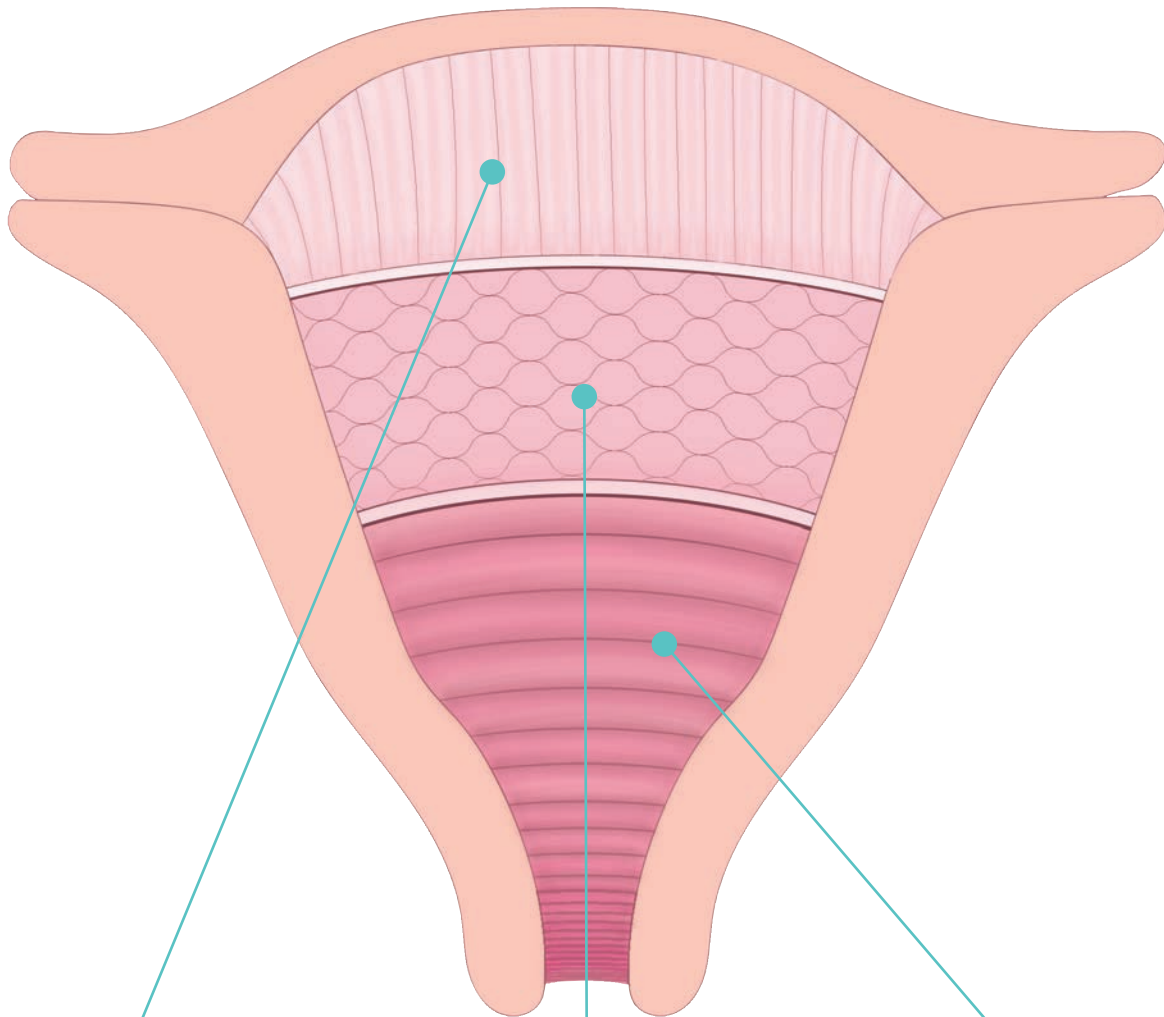

Outside Layer:



Outside Layer=
vertical muscle fibers

Middle Layer:



Middle Layer=
fibers interlaced with
blood vessels

Inside Layer:



Inside Layer=
circular fibers with rings
closer near the bottom